

**Patient Data**

Other names :  
Date of birth :  
Address :  
Town :  
Postcode :  
Count(r)y :  
Work Tel. :  
Mobile phone :  
Hospital no. :  
Insurance :  
GP

**Present Pregnancy**

Dates : Last period: 17/12/04  
Cycle : regular - LMP sure  
Conception : spontaneous  
EDD by dates : 23/09/05  
EDD by scan : 23/09/05  
Maternal blood group : A, Rhesus positive  
Weight : 85.0 kg  
Height : 160.0 cm  
Body mass index : 33.2




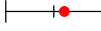
**Examination**

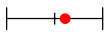

Date : 09/08/05

**Ultrasound**

Operator : Dr<sup>a</sup>. Marina do Vale  
FMF operator code : 20,521  
US system : VOLUSON 730  
transabdominal  
View : limitado por parede abdominal materna  
Gestational age : 33 weeks + 4 days

**Biometry / Anatomy**

BPD :	87.4 mm	
OFD :	110.1 mm	
HC :	310.2 mm	
AC :	310.2 mm	
FL :	64.6 mm	
HC/AC :	1.00	

Estimated fetal weight : Hadlock (BPD-HC-AC-FL)  
 2,451 g   
 Centile : 69.9  
 Fetal heart activity : present  
 Fetal movements : Perfil Biofisico 8/8  
 Presentation : cephalic  
 Placenta site : posterior high, Placenta grade Grannum 0  
 Amniotic fluid : Hidramnios  
 L. upper pool : 6.5 cm  
 R. upper pool : 8.1 cm  
 L. lower pool : 5.4 cm  
 R. lower pool : 9.1 cm  
 Deepest pool : 9.1 cm  
 AF Index : 29.1 cm   
 Cord : 3 vasos

**Doppler ultrasound  
 Umbilical artery**

PI : 1.03   
 RI : 0.66 

**Umbilical artery PI**



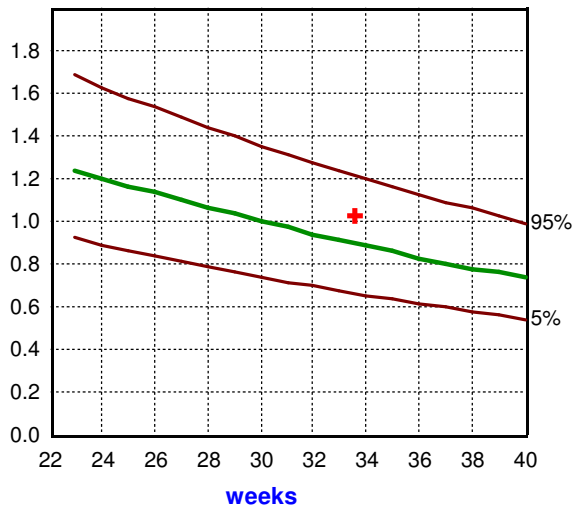

Parra, Lees et al; Fetal arterial and venous Doppler pulsatility index and time averaged velocity normal ranges, 2001

**Umbilical artery RI**



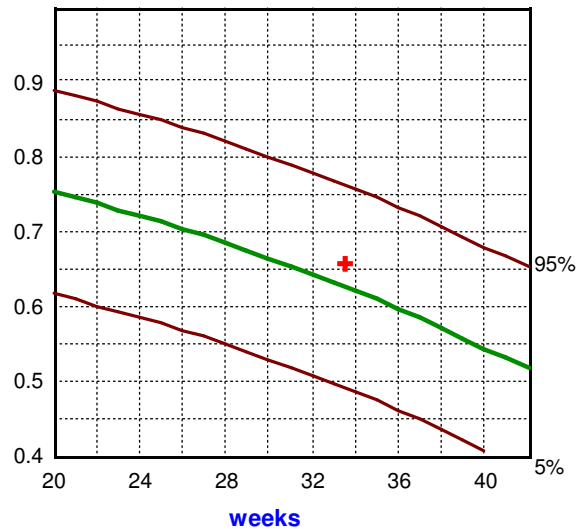

Schaffer KH, Salzburg (ATL UM9)

### Head circumference



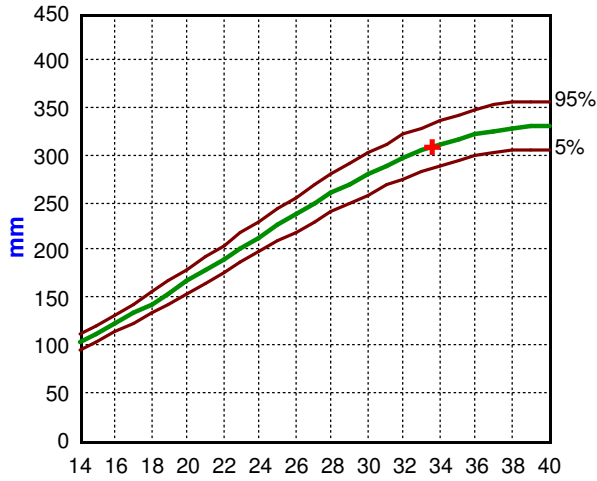

Snijders RJM, Nicolaides KH: Fetal biometry at 14-40 weeks gestation. *Ultrasound Obstet. Gynecol.* 4 (1994) 34-48

### Abdominal circumference



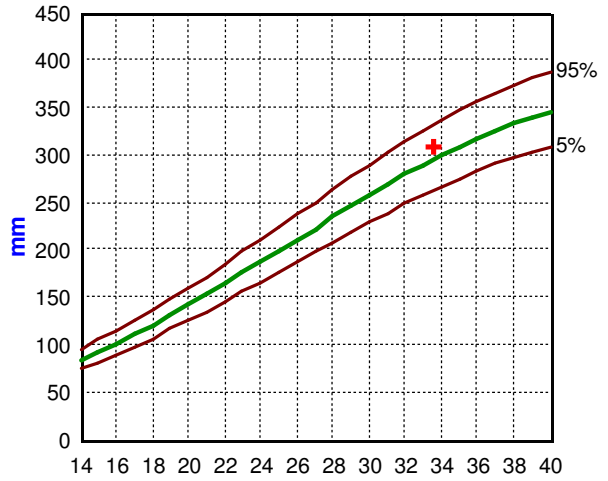

Snijders RJM, Nicolaides KH: Fetal biometry at 14-40 weeks gestation. *Ultrasound Obstet. Gynecol.* 4 (1994) 34-48

### Femur length



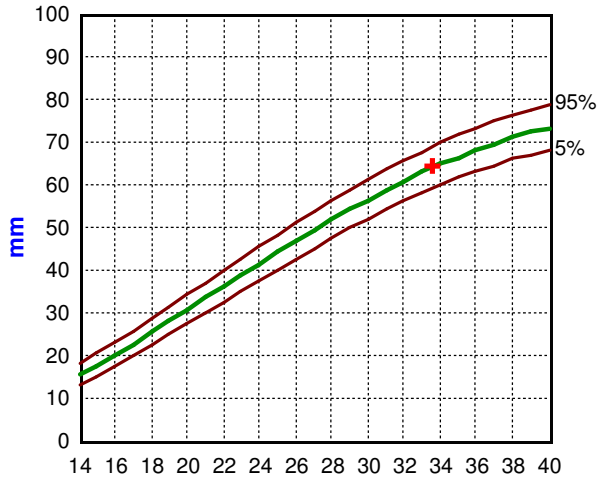

Snijders RJM, Nicolaides KH: Fetal biometry at 14-40 weeks gestation. *Ultrasound Obstet. Gynecol.* 4 (1994) 34-48

### Estimated Fetal Weight



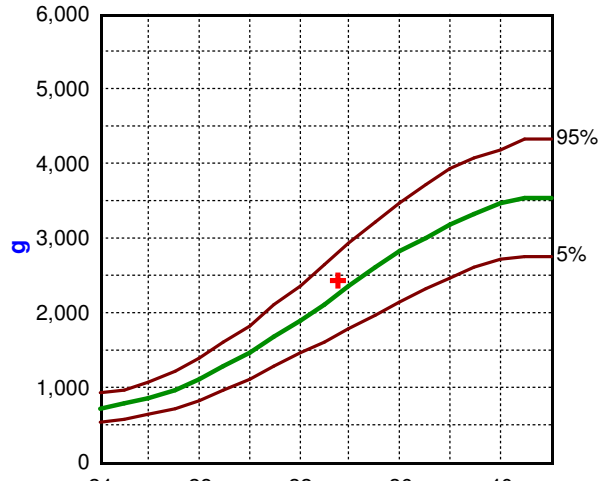

Yudkin et al. *Early Hum Dev.* 15 (1987) 45-52

### Amniotic Fluid Index



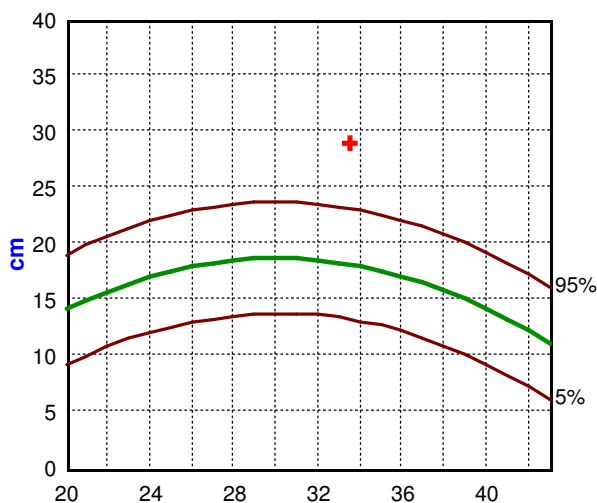

Nwosu et al. In: *BJOG* 100 (1993) p816-819

### Deepest pool



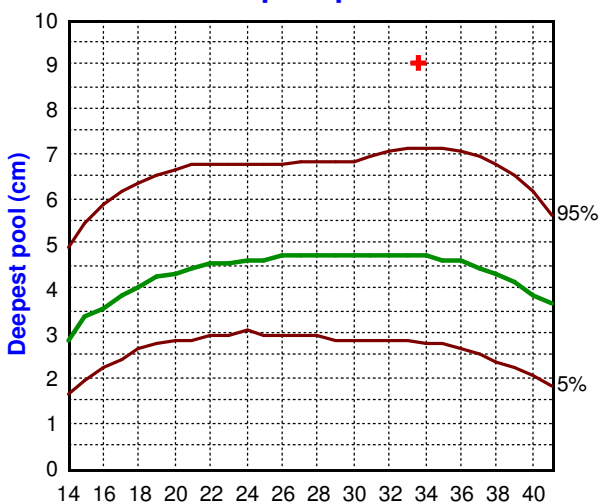

Magann et al. *Am J Obstet Gynecol.* Volume 182 Number 6

